

Clinical Quiz #1

A 6-month-old girl presents with abdominal distention and constipation. A barium enema reveals the findings below.



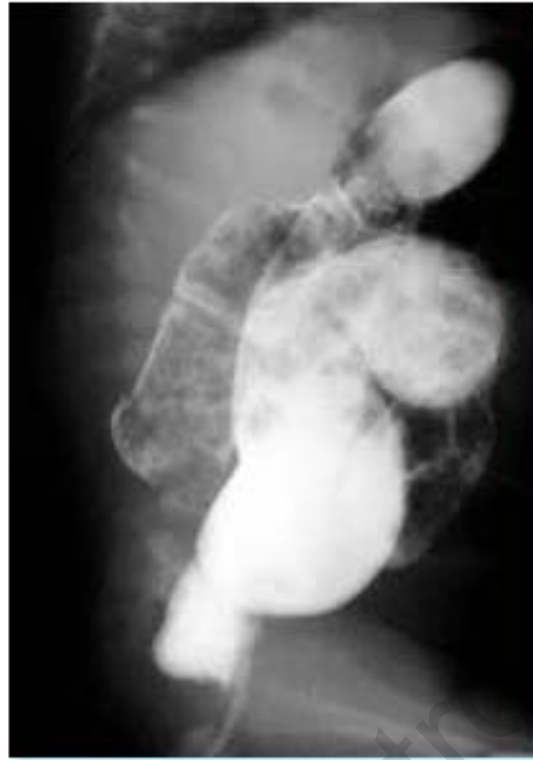

What is the diagnosis?
[Click for answers](#)

Pthaigod.com.org

Clinical Quiz #1

Diagnosis: Hirschsprung's disease

The barium enema reveals reverse rectosigmoid ratio and transitional zone at the sigmoid colon with dilation of the colon proximal to this area.

Pthaigastro.org