## **Clinical Quiz #4**

A 5-year-old boy presents with abdominal distention, billous vomiting, and obstipation. A plain abdominal radiography as shown below:

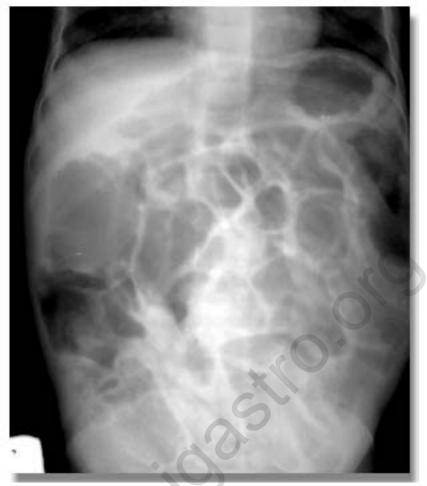

What is your diagnosis ? Click for anwers

Contributed by Nuthapong Ukarapol, MD. Chiang Mai University

## Clinical Quiz #4

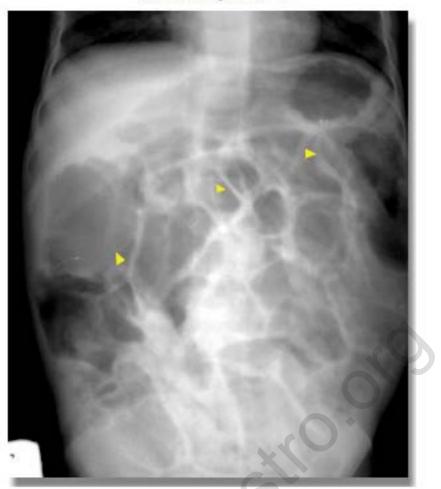

The plain abdominal radiograph shows generalized bowel dilatation with evidence of multiple opaque tubular structures in the intestinal lumen (arrows). There is no evidence of bowel perforation.

Diagnosis: Interestinal Ascariasis with bowel obstruction