

Clinical Quiz #11

A girl presented with prolonged jaundice during neonatal period. The investigations showed paucity of bile ducts without any features of Alagille's syndrome. She suffered from severe pruritus. According to the picture below:



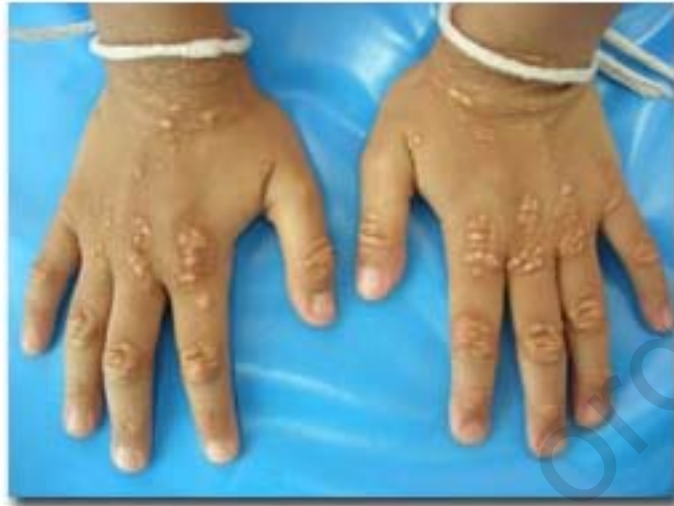

What is your diagnosis ?

[Click for answers](#)

Contributed by Nuthapong Ukarapol, MD. Chiang Mai University

Pthaigastri.org

Clinical Quiz #11

Diagnosis: Xanthoma

Pthaigastro.org