

Clinical Quiz #12

An infant presented with vomiting, abdominal distention and bleeding per rectum. The ultrasonography showed:



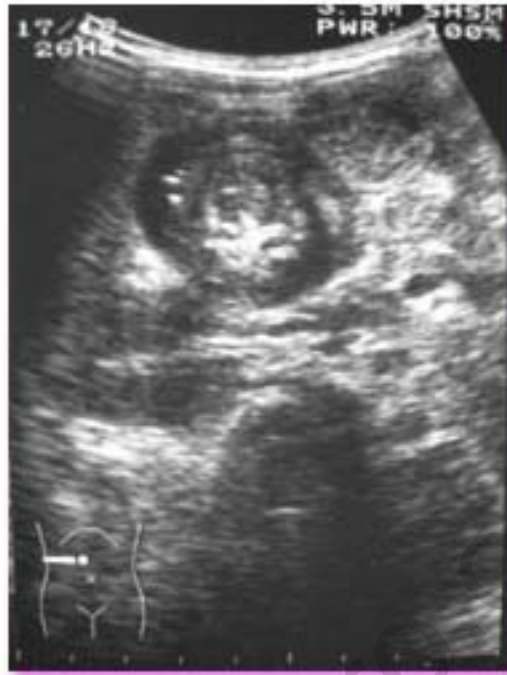

What is your diagnosis ?
[Click for answers](#)

Contributed by Nuthapong Ukarapol, MD. Chiang Mai University

Clinical Quiz #12

Diagnosis: Intussusception

The ultrasound shows a target lesion characteristic of intussusception.

Pthaigastro.org