

Clinical Quiz #13

A preterm neonate presents with abdominal distention and feeding intolerance. Plain abdominal radiograph shows:



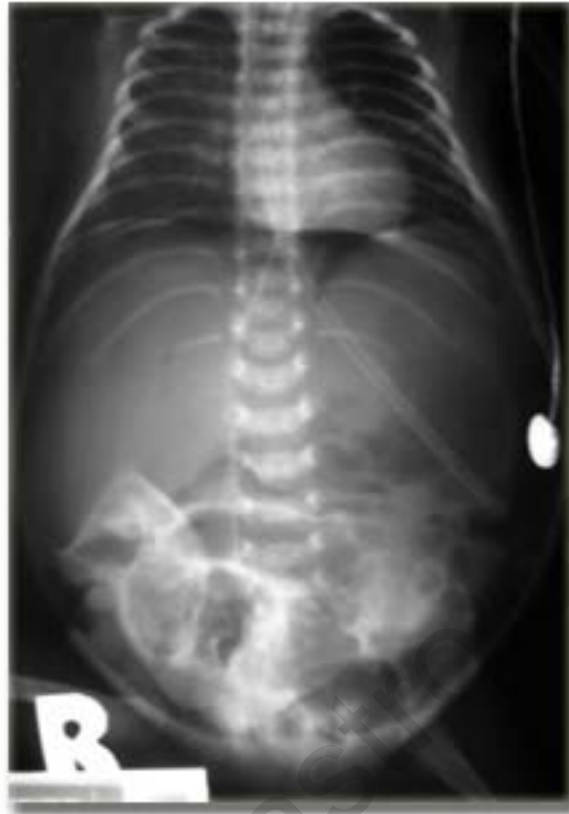

What is your radiologic diagnosis ?
[Click for answers](#)

Contributed by Nuthapong Ukarapol, MD. Chiang Mai University

Clinical Quiz #13

Diagnosis: Pneumoperitoneum

This patient is diagnosed as necrotizing enterocolitis.

Pthaigastro.org